## Calcified tendonitis of the rotator cuff. A review of this common shoulder pathology

Chrissovalantis Tsikrikas,1 Ioannis K. Triantafyllopoulos2

<sup>1</sup>Postgraduate Program "Metabolic Bone Diseases", National and Kapodistrian University of Athens , School of Medicine <sup>2</sup>Fifth Department of Orthopaedics, HYGEIA Hospital, Athens, Greece

#### Abstract

Calcified tendonitis is an acute or chronic painful condition due to the presence of calcium phosphate crystals within or around the tendons that form the rotator cuff.

The precise mechanism leading to the deposition of calcium crystals remains unclear. Factors that appear to contribute to this pathology are metabolic diseases (diabetes, thyroid hormone abnormalities), medication factors (e.g., corticosteroids), genetic predisposition of the individual, and overuse injuries.

Clinically, calcified tendonitis is usually asymptomatic. However, in some cases it is characterized by severe pain, which is more addressed in the morning. Many times, the intensity of the pain is so high that it inhibits movements, resulting in stiff shoulder joints. A simple x-ray is the most appropriate imaging method to diagnose the disease. As far as concerns the course of the disease, in many cases, an automatic resorption of calcium is observed while the symptoms recede. The precise mechanisms associated with absorption are unknown.

Numerous treatment options have been reported in the literature that are applied on a case-by-case basis and vary in efficacy.

Keywords: Calcified Tendonitis, Shoulder Stiffness, Shoulder Treatment, Rotator Cuff, Shoulder Pain.

#### Introduction

In 1872, Duplay was the first who described calcified tendonitis as a "painful shoulder periarthritis" [1]. In 1934, Codman was the first time who found that deposits were growing either inside or around the tendon of the rotator cuff, contrary to the earlier theory that the deposits had been developing in the subacromial bursa. [2] (**Figure 1**)

Shoulder tendonitis is the most frequently occur-

Corresponding Author Chrissovalantis Tsikrikas, tsikrikasval@yahoo.gr tel. +30-6932704449 ring painful disorder, characterized by the presence of calcified deposits in the rotor cuff tendons. The tendon of the supraspinatus muscle is the one mainly affected; rarely we find these problems in the tendon of the infraspinatus and the subscapularis muscle (**Table 1**) [3,4].

The prevalence of the disease is 2.7% in people without symptoms. It mainly attacks people aged from 30 to 60 years. Women appear to have the dis-

ease at a higher rate than men. Indeed, contrary to what is expected, the disease mainly attacks people who do sedentary work [5,6].

Calcified tendonitis is treated with the use of non-steroidal anti-inflammatory (NSAIDs), ultrasound-guided needling (UGN), physiotherapy, subachromial outburst, and extra-corporeal shock wave therapy (ESWT) [7,8]. In cases where conservative treatment does not work, surgical removal of calcium deposits is recommended [9,10].

#### Histopathology

According to Uhthoff, the evolutionary course of calcified tendonitis is divided into three stages: the pre-calcific, the calcifying, and the post-calcific [11].

In the pre-calcification stage, numerous factors stimulate the transformation of tendon cells into chondrocytes. The one that follows, the calcification stage, is subdivided into three different phases: the formation, the phase of rest and the absorption one. In general, the disease progresses with a pattern. Initially, amorphous calcium phosphate is deposited. Then, angiogenesis is developed and the calcium crystals are absorbed and the collagenosis of fibroblast damage takes place during the post-calcification stage [11].

Samples collected from the affected area either had the form of sandy hard mass or liquid-like toothpaste, or were an amorphous mass consisting of many small round or oval particles [12]. The material of these deposits, it is recognized as calcium carbonate (apatite) [13]. Carbonate apatite has been further classified as type A and B. Classification is based on positions occupied by carbonate ions in the molecule [14]. Studies on the chemical composition of calcification have found that, in different proportions, both types of apatite carbonate coexisted during the formation, resting and absorption phases [15].

Histochemical studies have shown the presence of extracellular vesicles, also known as microvesicles (MVs), in the area of the rotator cuff calcification. MVs vesicles are normally required for the formation of cartilage, bone and dentin. The attempt to correlate the specific finding with the pathogenesis of calcifying tendonitis has led to discovering that the deposition of calcium crystals is the result of an active and complex process involving the participation of alkaline phosphatase, proteins and enzymes, [11,16,17]. However, the expression of alkaline phosphatase and the presence of MVs are controversial in the international bibliography. On the other hand, it has been shown that despite osteopontin (OPN) is found in the formation phase its role has not been yet clarified. However, IL-1 and IL-18, as well as the inflammatory factor NLRP3, appear to play a critical role in absorption [16, 17]. The exact mechanism of the specific pathology has not yet revealed its data and thus all the information has not been clarified in its whole.

#### **Clinical symptoms**

The main clinical symptom is pain. Pain, in this condition, is considered to be a complication, as the latter remains primarily asymptomatic in most cases [18]. When calcified tendonitis becomes symptomatic, pain is acute and usually does not reflect below the middle part of the arm [19]. In the acute phase, the disease is so painful that it restricts shoulder's mobility. In the chronic or subacute phase, the pain may be acute but generally allows movement [20].

The occurrence of pain is due either to the inflammatory response to local chemical pathology or to direct mechanical irritation [21]. Four mechanisms that stimulate the onset of pain have been described: the chemical irritation of the tissue by calcium, the pressure of the tissues due to swelling, the impact on the subacromial bursa due to deposition and the chronic stiffness of the glenohumeral joint in a patient's effort to avoid severe pain [22].

Peptide P (neurotransmitter) is involved in the transmission of pain caused by  $A\delta$  / C fiber stimulation. It is expressed in the small aesthetic neurons of the tissues of the affected area. It

Is released from sensory neurons and plays an important role in mediating neurogenic inflammation [23]. Researchers who studied the relation between the amount of P in the subacromial bursa and the pain in patients with calcified tendonitis, have discovered an increase in the number of immunoreac-

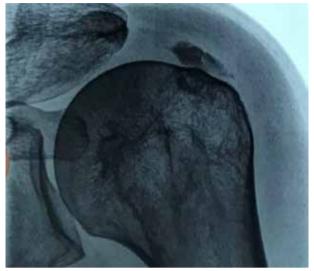

*Figure 1.* Shoulder plain x-ray showing calcification of the distal end of supraspinatus tendon.

tive nerve fibers in the tissues around calcification. These fibers were mainly located around the blood vessels, suggesting an active role of the peptide in regulating subsequent inflammation. They also hypothesize that both the mechanical (subacromial impingement) and the chemical agents (subacromial bursitis) could be a source of harmful stimuli, which cause increased amounts of substance P in the affected nerves. Therefore, it is found that inflammation of the subacromial bursa is the complication associated with pain of the shoulder girdle in patients with calcified tendinitis [23].

#### Imaging

The preferred imaging methods for the identification of calcified tendinitis is plain radiography (Xray) and ultrasound (US), mainly because calcium deposits are easily recognizable in both of the processes. In X-rays, calcium deposits appear to be homogeneous, amorphous, without rough distribution, allowing the differentiation from ectopic osteogenesis [24]. Ultrasound (US) is particularly effective for the diagnosis of calcified tendonitis, as it detects other pathological conditions that co-exist in the area (e.g. tendon injuries) [25]. High resolution ultrasound in combination with color Doppler allows the distinction between the state of formation and the absorption of calcium [26].

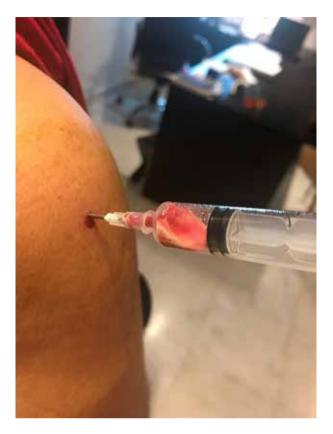

**Figure 2.** Needle aspiration of soft calcification of infraspinatus tendon during the initial inflammatory phase. The location of the calcification is identified easily above the skin by palpation of a bulky painful inflammatory area or by U/S guidance. (I.K.T. personal archive)

On the other hand, computed tomography offers excellent resolution for detecting calcium deposition as a compact or amorphous high-density hob; however, its cost and exposure limit its use. Finally, magnetic tomography should not be used as a first imaging form because the deposits appear as vague low signal regions at T1 and T2 and may not be recognized. In general, CT and MRI should only be selected for controversial cases [27].

#### Treatment

Conservative management of patients with calcified tendonitis of the shoulder is always the first treatment option. According to the literature, it utilizes the following means: non-steroidal anti-inflammatory (NSAIDs) to relieve pain, physiotherapy to maintain shoulder joint range of motion,

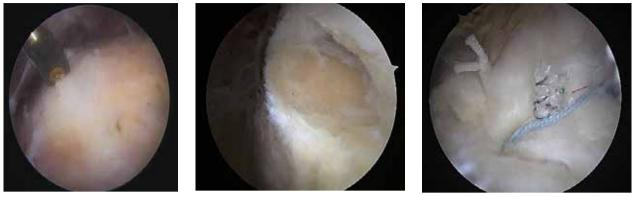

*Figure 3. Arthroscopic identification of the calcified tissue (a). Removal of the degenerated tendon (b). Repair of the tendon with re-attachment to its footprint (c) (I.K.T. personal archive)* 

extracorporeal shock waves therapy (ESWT), PRP (Platelet Rich Plasma), ultrasound-guided needling (UGN) and Surgical Treatment [28].

#### NSAIDs

Non-Steroidal Anti-Inflammatory Drugs are commonly used as the primary choice in the acute phase of calcified tendonitis of the rotator cuff both due to analgesia they offer and for their anti-inflammatory properties. Reducing pain is a key factor for maintaining the shoulder's motion range. As far as the Non-Steroidal Anti-Inflammatory Drugs concern, there is some thought give on the fact that they may adversely affect healing of the tendon-bone adhesion [29,30].

Determining the adverse effects of non-steroidal anti-inflammatory drugs, in terms of healing proves to be rather complicated; this is a mixture of interconnections between the mechanisms found in cellular level, including inhibitors of cyclooxygenase-1 (COX-1), the cyclooxygenase-2 (COX-2) and ways they are affected by the time of administration of the drugs [31].

The existing bibliography does not fully clarify whether the use of non-steroidal anti-inflammatory drugs adversely affects healing or not.

#### **Corticosteroid injections**

Cortisone injections may be applied mainly subacromialy and rarely intra-articularly. It should be noted that steroid infusion during the acute phase is often chosen. However, the works on this subject reflect the ambiguity of scientific community. Some studies showed that this method has positive results [32], other works label it as ineffective [33] while it has also been mentioned that it negative consequences because absorption of deposits is inhibited [34].

Finally, surgical removal is selected only in cases where conservative treatment will not produce the desired results.

#### Physiotherapy

The main role of physiotherapy in calcified tendonitis of the rotator cuff is to reduce pain in the affected and peripheral area of the lesion, as well as to maintain the range of motion of the shoulder joint.

Shock waves in the treatment of the disease are described below so no reference will be made to this chapter.

Passive mobilization by a physiotherapist or a continuous passive movement machine (CPM) device during the acute phase is an important tool for maintaining range of motion.

Myofascial therapy and trigger point therapy play an important role in reducing pain. [35] Natural remedies such as LASER, microwave diathermy, and TENS significantly help reduce pain and expand range of motion. In the second year, it is really important to strengthen the muscles of the shoulder girdle to maintain shoulder stability. [36]

It is significant to train the patient to avoid movements that cause subachromial friction, as well as to learn exercises that maintain the range of motion.

Table 1. The frequency of calcification in each tendon of the rotator cuff	
Prevalence rates of calcification in the anatomical structures of the rotator cuff [4]	
Supraspinatus tendon	63%
Supraspinatus Subscapularis tendon	20%
Subscapularis tendon	3%
Infraspinatus tendon	7%
Subacromial Bursa	7%

**Ultrasound-Guided Needling and Decompression** Ultrasound-guided needling was first performed using a radiograph by Comfort et al. [37]. Farin et al. first attempted to use ultrasound for saline wash [38]. (**Figure 2**)

Ultrasound-guided needling (UGN) is a treatment that can be performed easily with local anesthesia and at a low cost. In 2014, a study was published that involved 121 patients who applied the UGN technique. It was found that within three months of applying the method the results were satisfactory [39]. In a 2013 study, patients were divided into two groups, the first of which used UGN wash and corticosteroid infusion, and the second only corticosteroid infusion. Both groups showed improvement, but patients in the first group performed better [40]. However, a more recent comparative study concluded that the two groups had no significant statistically variance [41].

A systematic review of the bibliography on the efficacy of the UGN method in calcified tendonitis of the shoulder shows that studies do not provide strong evidence for the efficacy of the method. In addition, there is an extensive variation in the results, indicating that more reliable studies is a necessity [41]. In another systematic review, the UGN method is suggested as an alternative treatment when the initial conservative treatment has failed [42]

#### **Extracorporeal Shock Waves Therapy**

Extracorporeal shock waves therapy (ESWT) has been used to treat calcified tendinitis since the 1990s. This method is becoming increasingly popular and new research is being published on its dosing, duration and the number of sessions. Shock waves therapy can be generated by electromagnetic or piezoelectric devices. The categorization of shock waves in relation to energy appears as follows:

- (a) low energy (below 0.08 mJ / mm2)
- (b) medium energy (0.08-0.28 mJ / mm2)
- (c) high energy (0.28-0.60 mJ / mm2) [43].

In a research study in which the control group received placebo treatment, it was found that the results were better in the shock wave treatment group [44]. Various doses of ESWT energy have been indicated occasionally for the treatment of calcified tendonitis, and most authors have described positive clinical results with low and medium energy waves [43,47,48]. In a study comparing a dose of 0.3 mJ / mm2 versus two doses of 0.2 mJ / mm2, the former proved to be more effective [44]. Another study revealed that a dosage of 0.20 mJ / mm2 is more effective than 0.10 mJ / mm2 [45]. Albert et al. found positive results with high doses of ESWT. However, in this case the follow-up of patients lasted only three months and no significant decrease in the size of the deposition was observed on radiographs [46].

A comparative study between the UGN and ESWT methods showed that the UGN technique had better radiological and clinical results, although both groups showed improvement compared to the original findings [49]. In a 2018 research study, 66 patients with LCT were given a needle-guided xy-locaine infusion followed by a five-session ESWT session over a month. The results showed clinical improvement in patients and disappearance of deposition at the end of the fifth treatment [50].

#### PRP (Platelet Rich Plasma)

The use of PRP in the treatment of calcified tendonitis of the rotator cuff, based on the existing literature, does not appear to have positive results [51] although it should be noted that current research so far is not as extended as need.

#### **Surgical Treatment**

Arthroscopic treatment of rotator cuff calcified tendonitis has been described by many researchers as a treatment with positive results [52,53,54,55] (**Figure 3**) However, it is a fact that many heterogeneous techniques have been used as well as short-term comparative studies that have not convinced the scientific community which is the best technique that can effectively tackle the problem.

In the international bibliography there is a controversy as far as concerns the need for complete removal of calcium. Several researchers appear to associate successful outcomes of surgery with complete absence of calcareous tendons [57,58,59]. However, the view that total removal of calcium deposits is not necessary is strongly supported, since cellular absorption begins from the surgical incision site of the affected tendon. Several studies even confirm that there was no difference in functional outcome between patients with calcified residues and patients who had been fully calcified [54,55,56].

The issue of surgical repair of the tendon also causes controversy. Researchers argue that the tendon should not be repaired in all cases, as it results in natural healing [57]. However, researchers who studied a group of patients who underwent complete removal of calcium deposits without tendon repair after 24 months of ultrasound monitoring [56] found that 31% of those patients developed defective healing in the rotator cuff.

The necessity of acromioplasty is another controversial issue regarding the surgical treatment of shoulder calcified tendonitis. Many studies have considered acromioplasty as a routine treatment for rotor pedal calcifications [60,61]. However, other studies have not confirmed the benefit of additional subachromial decompression [52]. Marder et al. performed a comparative study between a group of 25 patients who underwent arthroscopic calcification, and a group of 25 patients who underwent calcification and simultaneous acromioplasty. Finally, acromioplasty was found beneficial because it delayed both the elimination of pain and ultimately the recovery [63].

#### Conclusion

Calcified tendonitis of the rotator cuff, although commonly found in clinical practice, has many areas yet to be discovered in terms of the factors that play a significant role in its formation. At the same time, there is great controversy about the most appropriate therapeutic method to achieve full functional recovery of the patient.

#### **Conflict of interest**

The authors declare no conflicts of interest.

### References

- Duplay S. De la peri-arthrite scapulo-humerale et des raideurs de l'epaule qui en sont la consequence. Arch Gen Med. 1872 ;20:513–542.
- 2. Codman EA. The Shoulder: Rupture of the Supraspinatus Tendon and Other Lesions in or about the Subacromial Bursa. Boston: Thomas Todd Co; 1934.
- Speed CA, Hazleman BL. Calcific tendinitis of the shoulder. N Engl J Med. 1999; 340:1582–1584.
- Loew M, Jurgowski W, Mau HC, et al. Treatment of calcifying tendinitis of rotator cuff by extracorporeal shock waves: A preliminary report. J Shoulder Elbow Surg. 1995;4:101–106.
- 5. Rathbun JB, Macnab I. The microvascular pattern of

the rotator cuff. J Bone Joint Surg Br. 1970; 52:540-553.

- Booth RE, Jr, Marvel JP., Jr Differential diagnosis of shoulder pain. Orthop Clin North Am. 1975; 6:353– 379.
- Gosens T, Hofstee DJ. Calcifying tendinitis of the shoulder: advances in imaging and management. Curr Rheum Rep. 2009; 11:129–134.
- Farin PU, Räsänen H, Jaroma H, et al. Rotator cuff calcifications: treatment with ultrasound-guided percutaneous needle aspiration and lavage. Skeletal Radiol. 1996; 25:551–554.
- 9. Serafini G, Sconfienza LM, Lacelli F, et al. Rotator cuff calcific tendinitis: short-term and 10-year outcomes

after two-needle US-guided percutaneous treatment. Non randomized controlled trial. Radiology. 2009; 252:157–164.

- del Cura JL, Torre I, Zabala R, et al. Sonographically guided percutaneous needle lavage in calcific tendinitis of the shoulder: short- and long-term results. AJR Am J Roentgenol. 2007;189:W128–134.
- 11. Uhthoff HK, Sarkar K, Maynard JA. Calcifying tendinits: a new concept of its pathogenesis. Clin Orthop Relat Res. 1976; 118:164–168.
- Oliva F, Via AG, Maffulli N. Physiopathology of intratendinous calcific deposition. BMC Med. 2012; 10:95.
- Hamada J, Tamai K, Ono W, Saotome K. Does the nature of deposited basic calcium phosphate crystals determine clinical course in calcific periarthritis of the shoulder? J Rheumathol. 2006; 33:326–332.
- Penel G, Leroy G, Rey C, Bres E. MicroRaman spectral study of the PO4 and CO3 vibrational modes in synthetic and biological apatites. Calcif Tissue Int. 1998; 63:475–481.
- Chiou HJ, Hung SC, Lin SY, Wei YS, Li MJ. Correlations among mineral components, progressive calcification process and clinical symptoms of calcific tendonitis. Rheumatology. 2010;49:548–555.
- Archer R, Bayley J, Archer C, Ali S. Cell and matrix changes associated with pathological calcification of the human rotator cuff tendons. J Anat. 1993;182:1– 12.
- 17. Gohr CM, Fahey M, Rosenthal AK. Calcific tendonitis: a model. Connect Tissue Res. 2007;48:286–291.
- Merolla G, Dave AC, Paladini P, Campi F, Porcellini G (2014) Ossifying tendinitis of the rotator cuff after arthroscopic excision of calcium deposits: two case reports and literature review. J Orthop Traumatol 15 [Epub ahead of print]
- Bayam L, Ahmad MA, Naqui SZ, Chouhan A, Funk L. Pain mapping for common shoulder disorders. Am J Orthop. 2011;40(7):353–358.
- 20. Spivey JL, Carrell TM. Severe pain in the shoulder with no history of trauma. Calcific tendinitis. JAAPA. 2009;22(4):59–60.
- 21. Hurt G, Baker CL., Jr Calcific tendinitis of the shoulder. Orthop Clin North Am. 2003;34:567–575.

- Neer CS., II. Less frequent procedures. In: Neer CS II, editor. Shoulder reconstruction. Philadelphia: WB Saunders; 1990. pp. 421–485.
- 23. Gotoh M, Hamada K, Yamakawa H, Inoue A, Fukuda H. Increased substance P in subacromial bursa and shoulder pain in rotator cuff diseases. J Orthop Res. 1998;16(5):618–621.
- 24. Gosens T, Hofstee DJ. Calcifying tendinitis of the shoulder: advances in imaging and management. Curr Rheumatol Rep. 2009;11(2):129–134.
- 25. Le Goff B, Berthelot JM, Guillot P, Glémarec J, Maugars Y. Assessment of calcific tendonitis of rotator cuff by ultrasonography: comparison between symptomatic and asymptomatic shoulders. Joint Bone Spine. 2010;77:258–263.
- Martinoli C, Bianchi S, Prato N, Pugliese F, Zamorani MP, Valle M, Derchi LE. US of the shoulder: non-rotator cuff disorders. RadioGraphics. 2003;23:381–401.
- 27. Flemming DJ, Murphey MD, Shekitka KM, Temple HT, Jelinek JJ, Kransdorf MJ. Osseous involvement in calcific tendinitis: a retrospective review of 50 cases. AJR Am J Roentgenol. 2003;181:965–972.
- Ogon P, Suedkamp NP, Jaeger M, Izadpanah K, Koestler W, Maier D. Prognostic factors in nonoperative therapy for chronic symptomatic calcific tendinitis of the shoulder. Arthritis Rheum. 2009;60(10):2978– 2984. doi: 10.1002/art.24845. [PubMed] [CrossRef]
- Brown KM, Saunders MM, Kirsch T, Donahue HJ, Reid JS. Effect of COX-2-specific inhibition on fracture-healing in the rat femur. J Bone Joint Surg Am. 2004;86-a:116–123.
- Connizzo BK, Yannascoli SM, Tucker JJ, et al. The detrimental effects of systemic Ibuprofen delivery on tendon healing are time-dependent. Clin Orthop Relat Res. 2014;472:2433–2439.
- 31. Gerstenfeld LC, Al-Ghawas M, Alkhiary YM, et al. Selective and nonselective cyclooxygenase-2 inhibitors and experimental fracture-healing. Reversibility of effects after short-term treatment. J Bone Joint Surg Am. 2007;89:114–125. [PubMed] [Google Scholar]
- Uhthoff H, Sarkar K, Maynard J. Calcifying tendinitis: a new concept of its pathogenesis. Clin Orthop Relat Res. 1976;118:164–168.

- 33. Noel E, Carillon Y, Gaillard T, Bouvier M. Needle aspiration irrigation in calcifying tendinitis of rotator cuff. In: Gazielly DF, Gleyze PT, editors. The cuff. Paris: Elsevier; 1997. pp. 152–157.
- Tillander B, Franzen LE, Karlsson MH, Norlin R. Effect of steroid injections on the rotator cuff: an experimental study in rats. J Shoulder Elbow Surg. 1999;8(3):271–274. doi: 10.1016/S1058-2746(99)90141-6.
- G. Fryer, L. Hodgson. The effect of manual pressure release on myofascial trigger points in the upper trapezius muscle. J.Bodyw. Mov. Ther., 9 (4) (2005), pp. 248-255
- Haik, M.N.; Alburquerque-Sendin, F.; Moreira, R.F.; Pires, E.D.; Camargo, P.R. Effectiveness of physical therapy treatment of clearly defined subacromial pain: a systematic review of randomised controlled trials. Br. J. Sports Med. 2016, 50, 1124–1134,
- Comfort TH, Arafiles R. Barbotage of the shoulder with image-intensified fluoroscopic control of needle placement for calcified tendinitis. Clin Orthop Relat Res. 1978;135:171–178.
- Farin PU, Jaroma H, Soimakallio S. Rotator cuff calcifications: treatment with US-guided technique. Radiology. 1995;195(3):841–843. doi: 10.1148/radiology.195.3.7754018.
- 39. Castillo-González FD, Ramos-Álvarez JJ, Rodríguez-Fabián G, González-Pérez J, Calderón- Montero J. Treatment of the calcific tendinopathy of the rotator cuff by ultrasound-guided percutaneous needle lavage. Two years prospective study. Muscles Ligaments Tendons J. 2014;4(2):220–225.
- 40. de Witte PB, Selten JW, Navas A, Nagels J, Visser CP, Nelissen RG, Reijnierse M. Calcific tendinitis of the rotator cuff: a randomized controlled trial of ultrasound-guided needling and lavage versus subacromial corticosteroids. Am J Sports Med. 2013;41(7):1665–1673.
- 41. De Witte, P. B., Kolk, A., Overes, F., Nelissen, R. G. H. H., & Reijnierse, M. (2017). Rotator Cuff Calcific Tendinitis: Ultrasound-Guided Needling and Lavage Versus Subacromial Corticosteroids: Five-Year Outcomes of a Randomized Controlled Trial. The American Journal of Sports Medicine, 45(14), 3305–3314.

- Vignesh KN, McDowall A, Simunovic N, Bhandari M, Choudur HN. Efficacy of ultrasound- guided percutaneous needle treatment of calcific tendinitis. AJR Am J Roentgenol. 2015;204(1):148–152.
- 43. Yi-Cheng Wu, Wen-Chung Tsai, Yu-Kung Tu, Tung-Yang Yu. Comparative Effectiveness of Nonoperative Treatments for Chronic Calcific Tendinitis of the Shoulder: A Systematic Review and Network Meta-Analysis of Randomized Controlled Trials. Archives of Physical Medicine and Rehabilitation 2017;98:1678-92.
- 44. Rompe JD, Kirkpatrick CJ, Kullmer K, Schwitalle M, Krischek O. Dose-related effects of shock waves on rabbit tendo Achillis: a sonographic and histological study. J Bone Jt Surg Br. 1998;80(3):546–552.
- 45. Farr S, Sevelda F, Mader P, Graf A, Petje G, Sabeti-Aschraf M. Extracorporeal shockwave therapy in calcifying tendinitis of the shoulder. Knee Surg Sports Traumatol Arthrosc. 2011;19(12):2085–2089.
- 46. Ioppolo F, Tattoli M, Di Sante L, Attanasi C, Venditto T, Servidio M, Cacchio A, Santilli V. Extracorporeal shock-wave therapy for supraspinatus calcifying tendinitis: a randomized clinical trial comparing two different energy levels. Phys Ther. 2012;92(11):1376–1385.
- 47. Albert JD, Meadeb J, Guggenbuhl P, Marin F, Benkalfate T, Thomazeau H, Chalès G. High-energy extracorporeal shock-wave therapy for calcifying tendinitis of the rotator cuff: a randomised trial. J Bone Jt Surg Br. 2007;89(3):335–341.
- Hsu CJ, Wang DY, Tseng KF, Fong YC, Hsu HC, Jim YF. Extracorporeal shock wave therapy for calcifying tendinitis of the shoulder. J Shoulder Elbow Surg Br. 2008;17(1):55–59.
- Daecke W, Kusnierczak D, Loew M. Long-term effects of extracorporeal shockwave therapy in chronic calcific tendinitis of the shoulder. J Shoulder Elbow Surg. 2002;11(5):476–480
- 50. Kim YS, Lee HJ, Kim YV, Kong CG. Which method is more effective in treatment of calcific tendinitis in the shoulder? Prospective randomized comparison between ultrasound-guided needling and extracorporeal shock wave therapy. J Shoulder Elbow Surg. 2014;23(11):1640–1646.

- Verhaegen, F., Brys, P., & Debeer, P. (2016). Rotator cuff healing after needling of a calcific deposit using platelet-rich plasma augmentation: a randomized, prospective clinical trial. Journal of Shoulder and Elbow Surgery, 25(2), 169–173.
- 52. Pakos, E., Gkiatas, I., Rakkas, G., Papadopoulos, D., Gelalis, I., Vekris, M., & Korompilias, A. (2018). Calcific deposit needling in combination with extracorporeal shock wave therapy (ESWT): A proposed treatment for supraspinatus calcified tendinopathy. SICOT-J, 4, 45.
- El Shewy MT. Arthroscopic removal of calcium deposits of the rotator cuff: a 7-year follow-up. Am J Sports Med. 2011; 39:1302–1305.
- 54. Jacobs R, Debeer P. Calcifying tendinitis of the rotator cuff: functional outcome after arthroscopic treatment. Acta Orthop Belg. 2006; 72:276–281.
- Oliva F, Via AG, Maffulli N. Physiopathology of intratendinous calcific deposition. BMC Med. 2012; 10:95.
- Seil R, Litzenburger H, Kohn D, Rupp S. Arthroscopic treatment of chronically painful calcifying tendinitis of the supraspinatus tendon. Arthroscopy. 2006; 22:521–527. [PubMed]Hurt G, Baker CL. Calcific tendinitis of the shoulder. Orthop Clin North Am.

2003; 34:567-575.

- Jerosch J, Strauss JM, Schmiel S. Arthroscopic treatment of calcific tendinitis of the shoulder. J Shoulder Elbow Surg. 1998; 7:30–37.
- 58. Rizzello G, Franceschi F, Longo UG, et al. Arthroscopic management of calcific tendinopathy of the shoulder – do we need to remove all the deposit? Bull NYU Hosp Joint Dis. 2009; 67:330–333.
- DE Witte PB, Selten JW, Navas A, et al. Calcific tendinitis of the rotator cuff: a randomized controlled trial of ultrasound-guided needling and lavage versus subacromial corticosteroids. Am J Sports Med. 2013;41:1665–1673.
- Seyahi A, Demirhan M. Arthroscopic removal of intraosseous and intratendinous deposits in calcifying tendinitis of the rotator cuff. Arthroscopy. 2009;25:590–596.
- Maier D, Jaeger M, Izadpanah K, Bornebusch L, Suedkamp NP, Ogon P. Rotator cuff preservation in arthroscopic treatment of calcific tendinitis. Arthroscopy. 2013; 29:824–831.
- 62. Marder RA, Heiden EA, Kim S. Calcific tendonitis of the shoulder: is subacromial decompression in combination with removal of the calcific deposit beneficial? J Shoulder Elbow Surg. 2011; 20:955– 960.

# CIte this paper as

Tsikrikas C, Triantafyllopoulos IK. Calcified tendonitis of the rotator cuff. A review of this common shoulder pathology. *Acta Orthop Trauma Hell* 2024; 75(1): 32-40.